













## Nodular Basal Cell Carcinoma with Deep Margin Containing Benign Parotid Salivary Gland Tissue

## Pearls

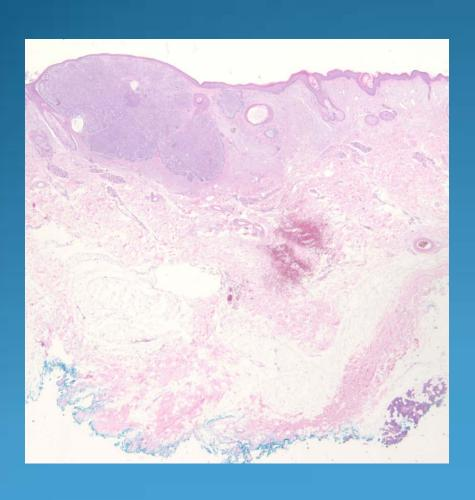

- Head and Neck excisions may occasionally contain salivary gland tissue
- Need to be aware of the histology of normal salivary gland tissue to avoid overdiagnosis of a glandular malignancy